第3回 名古屋SJCD 歯周補綴コース

ケースプレゼンテーション

伊藤歯科医院
石田 悟



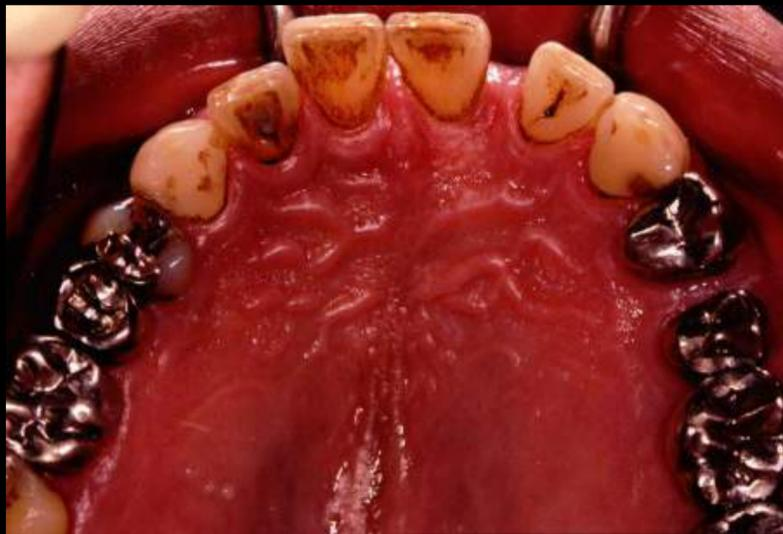

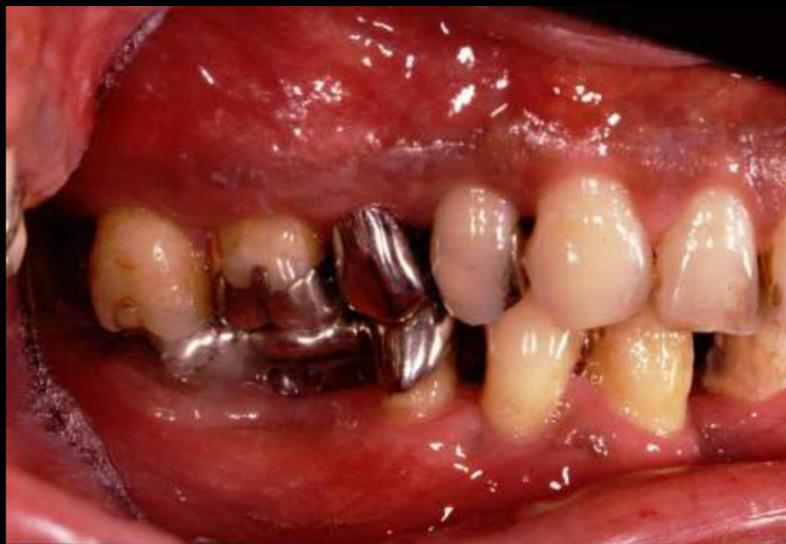

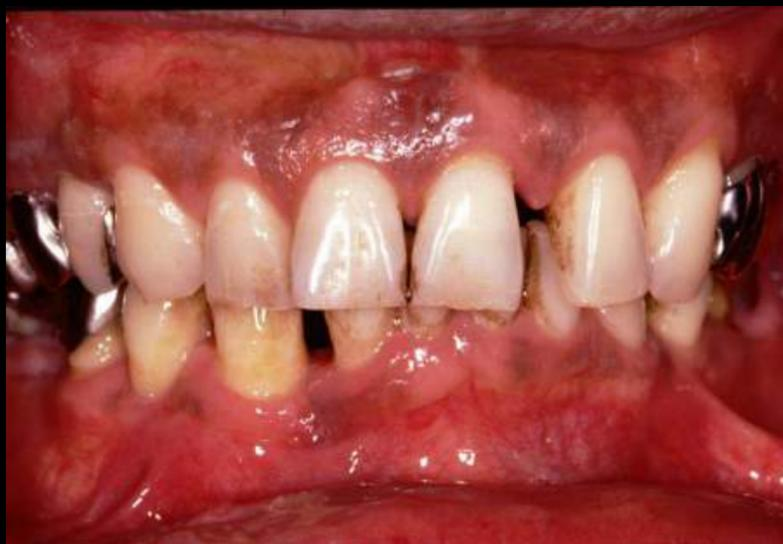

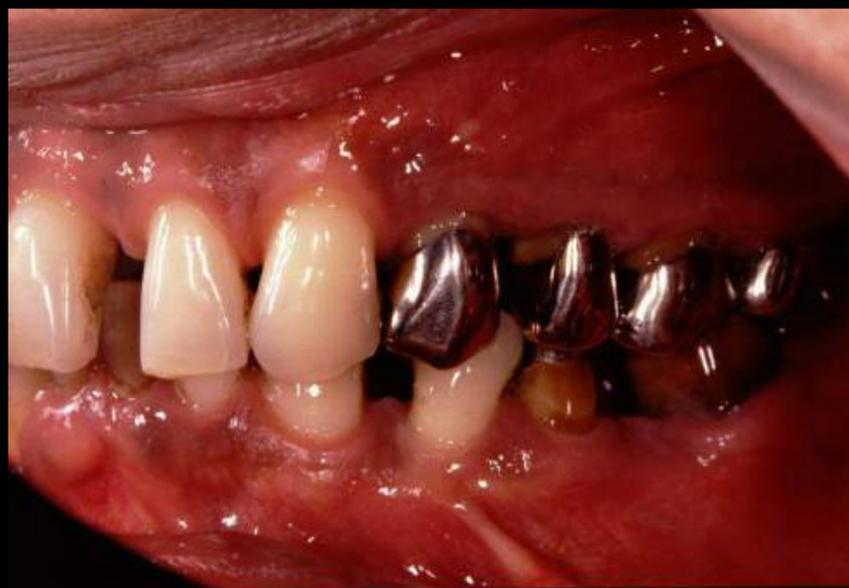

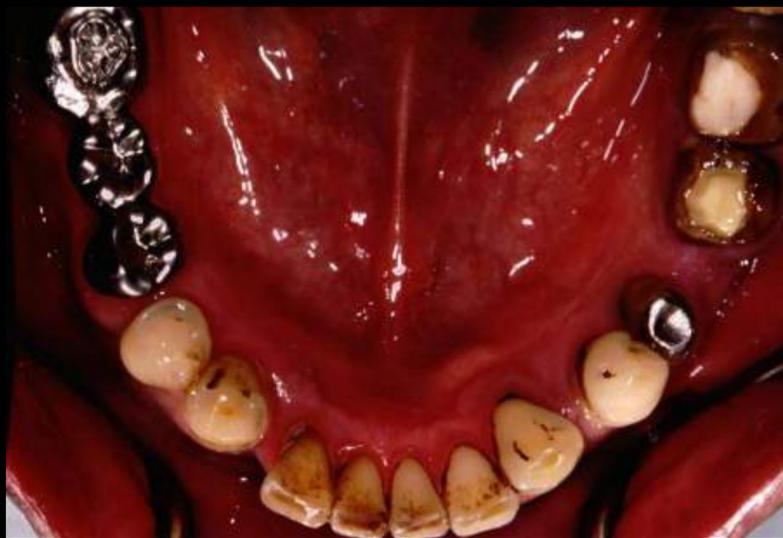

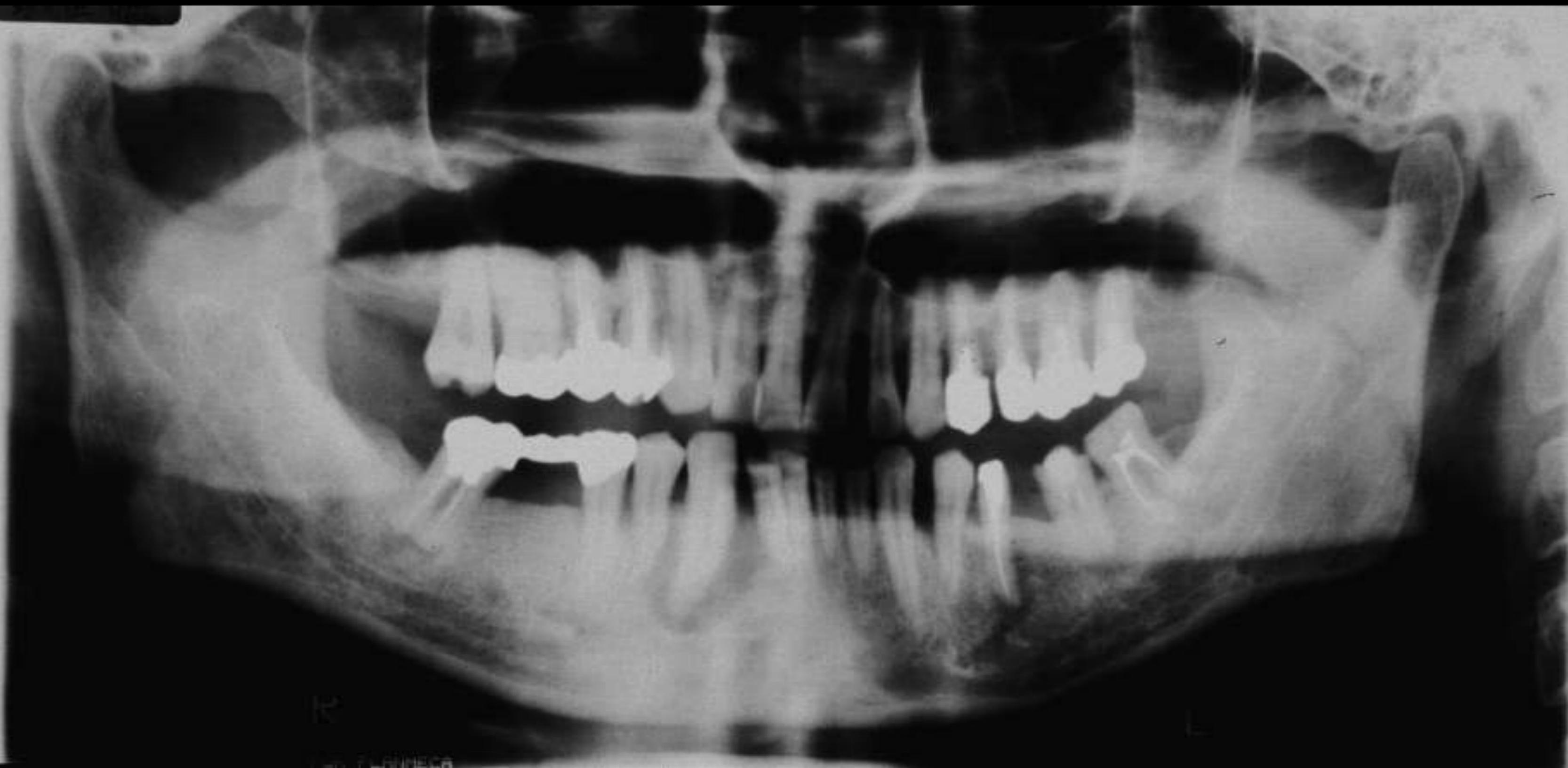

R

DR. FLORINCA



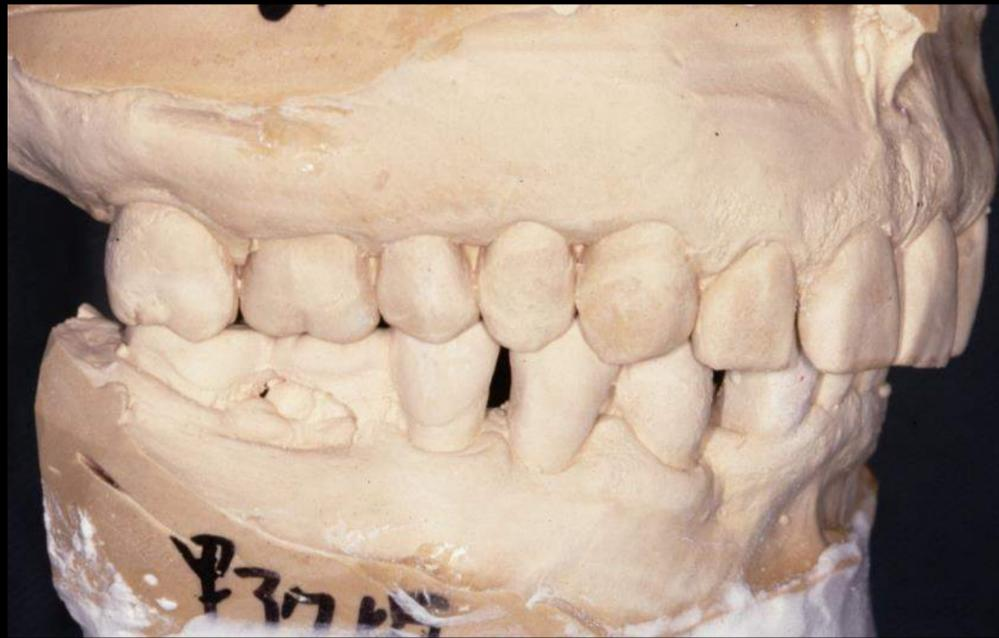

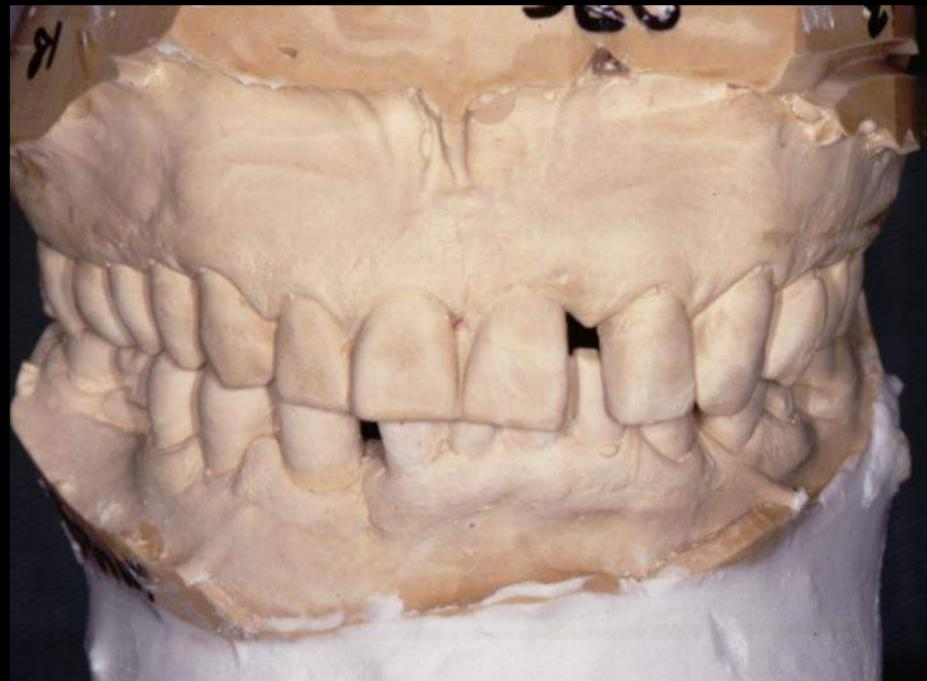

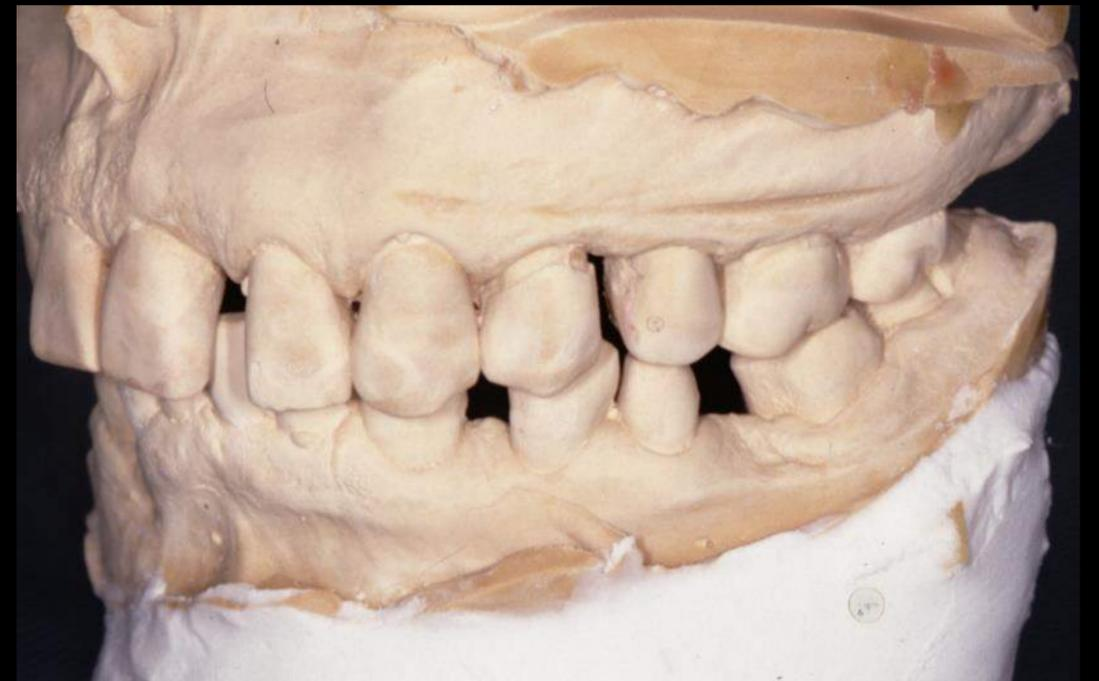

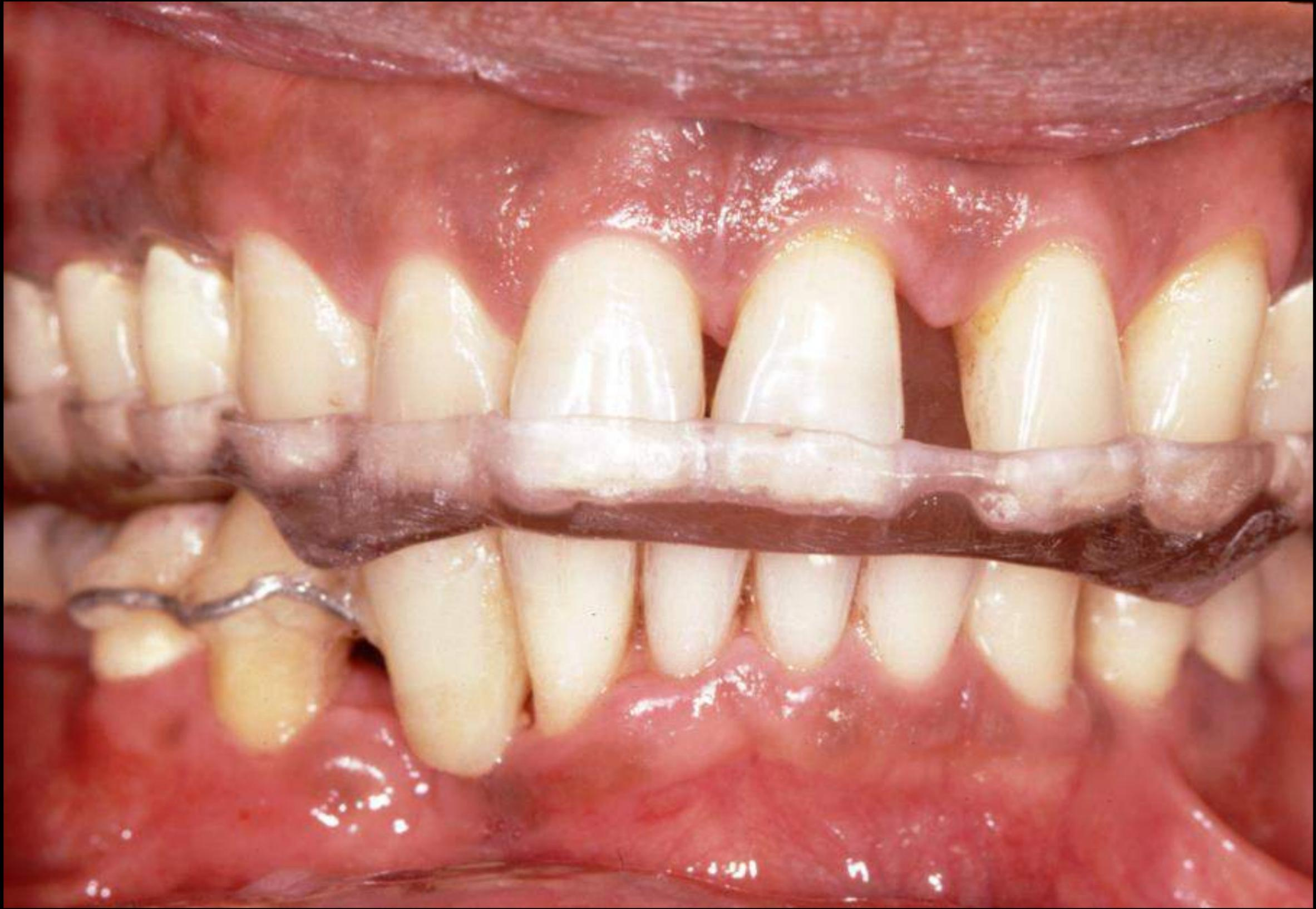

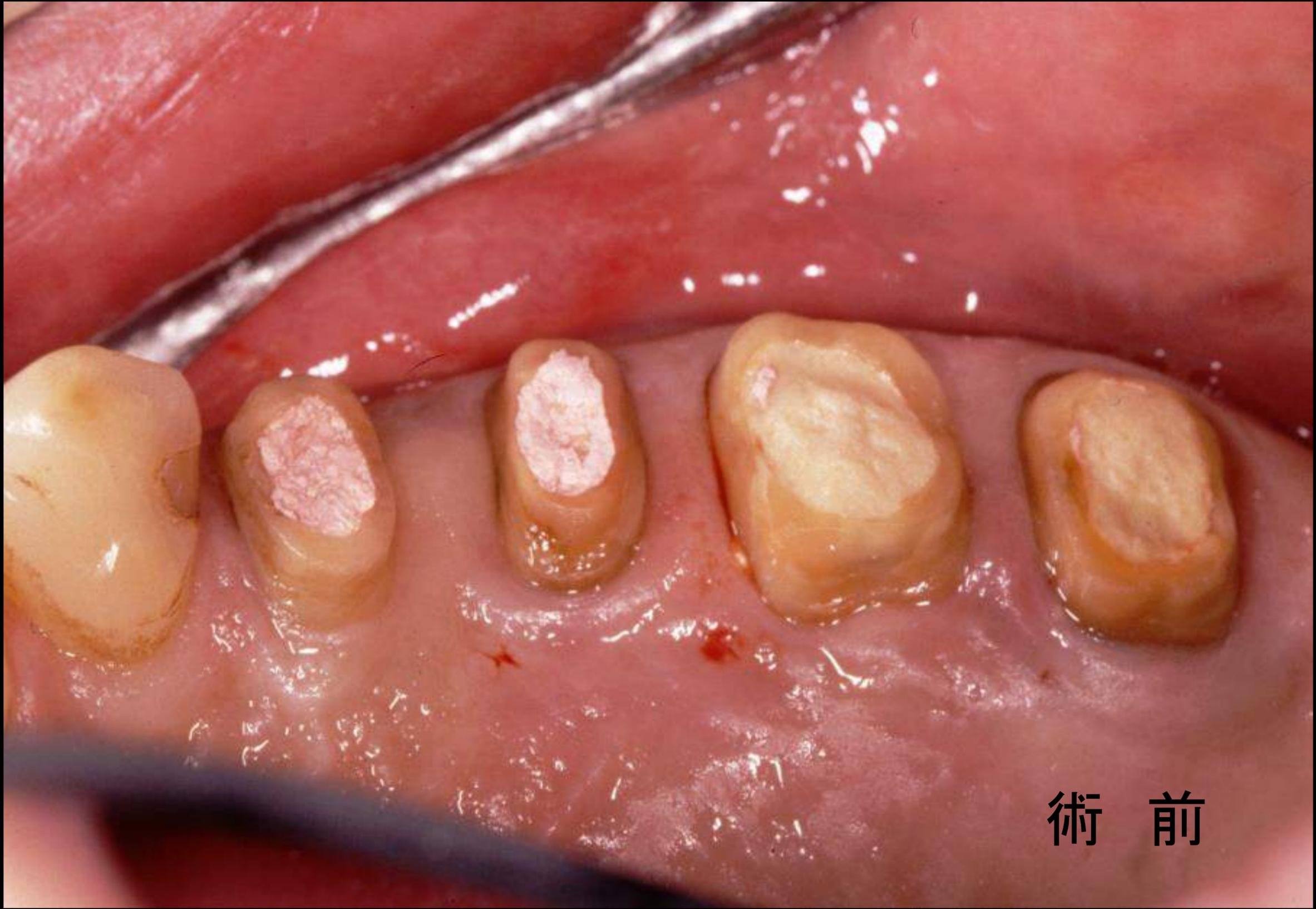

術前



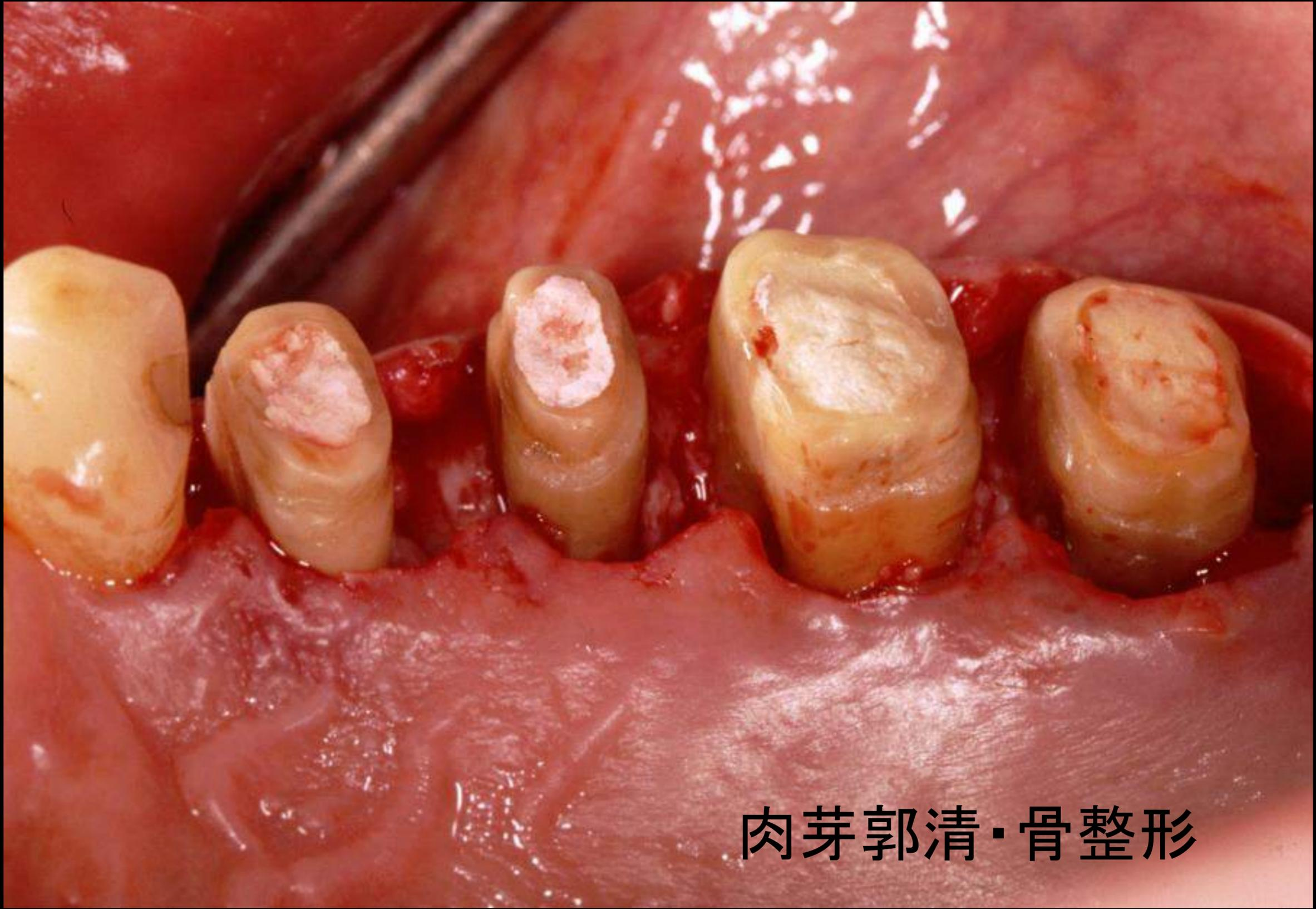

肉芽廓清·骨整形



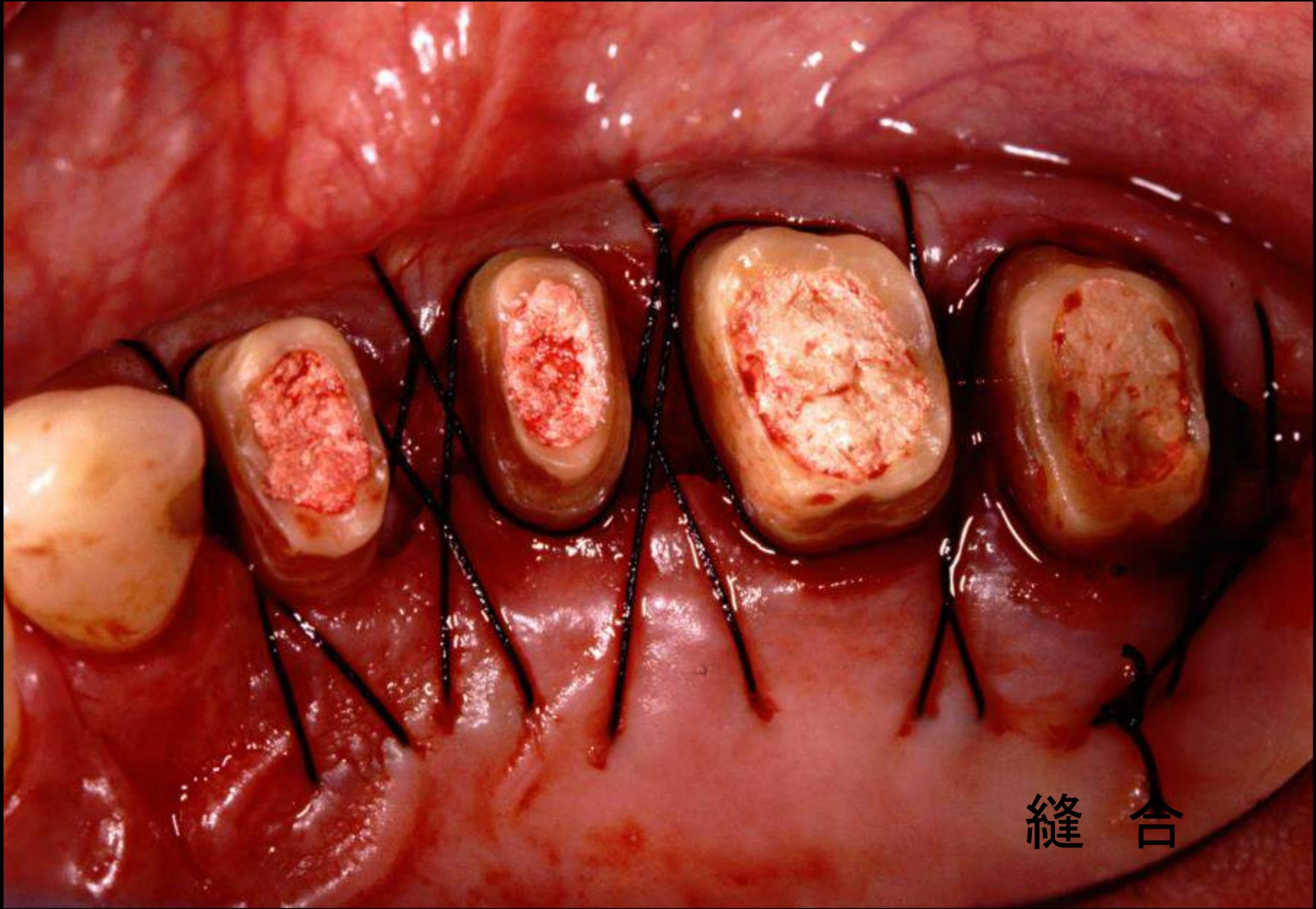

縫合



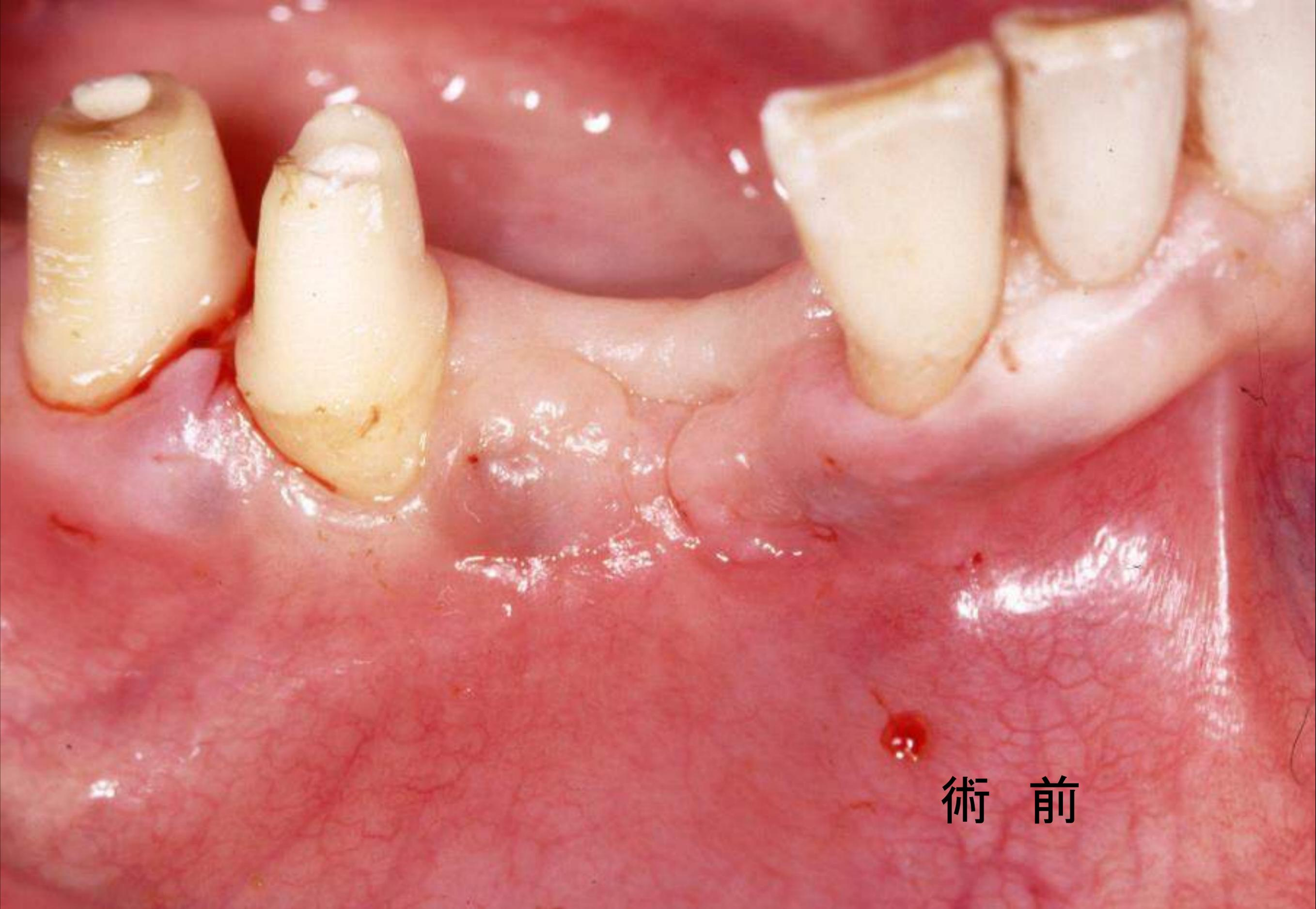

術前



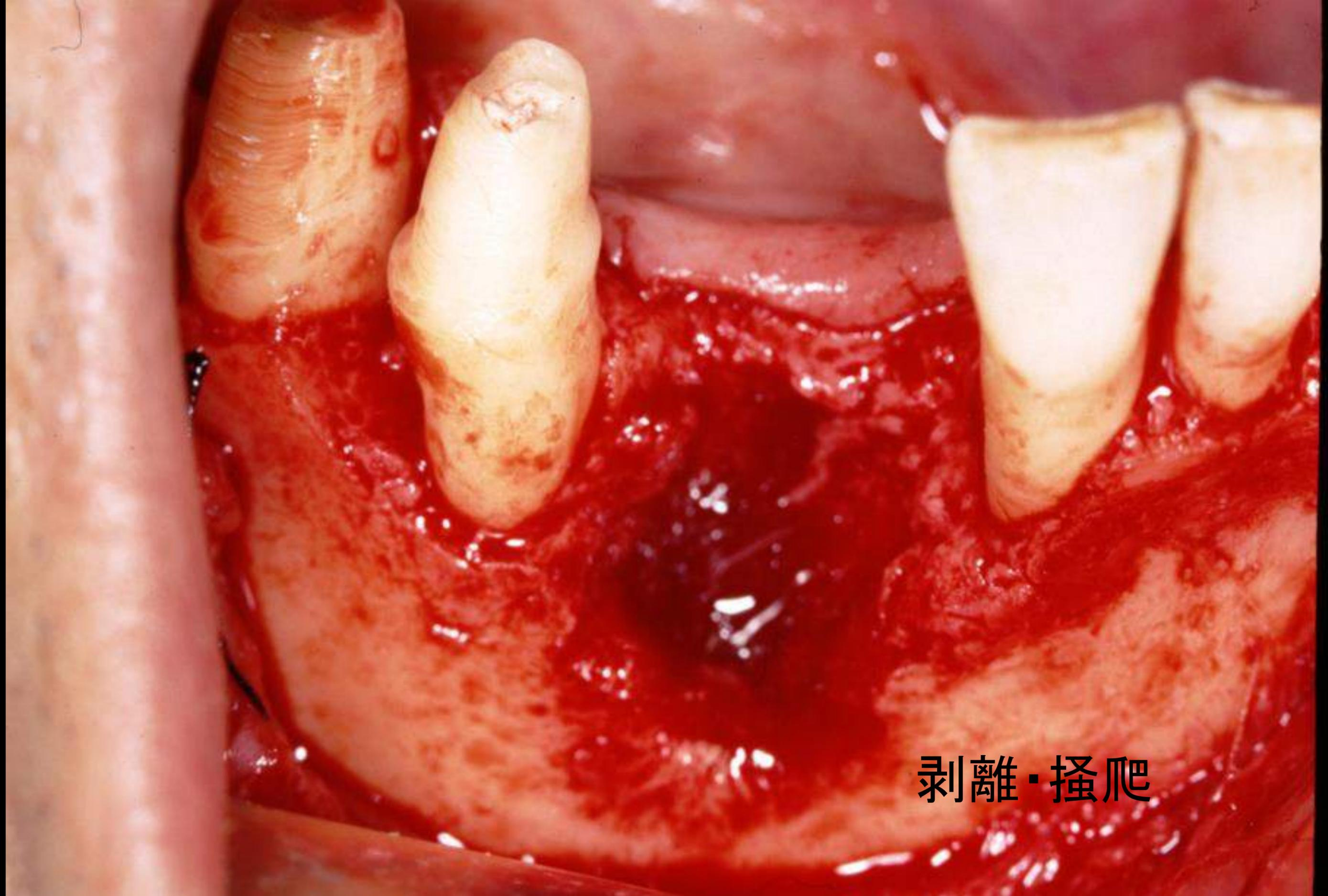

剝離・搔爬



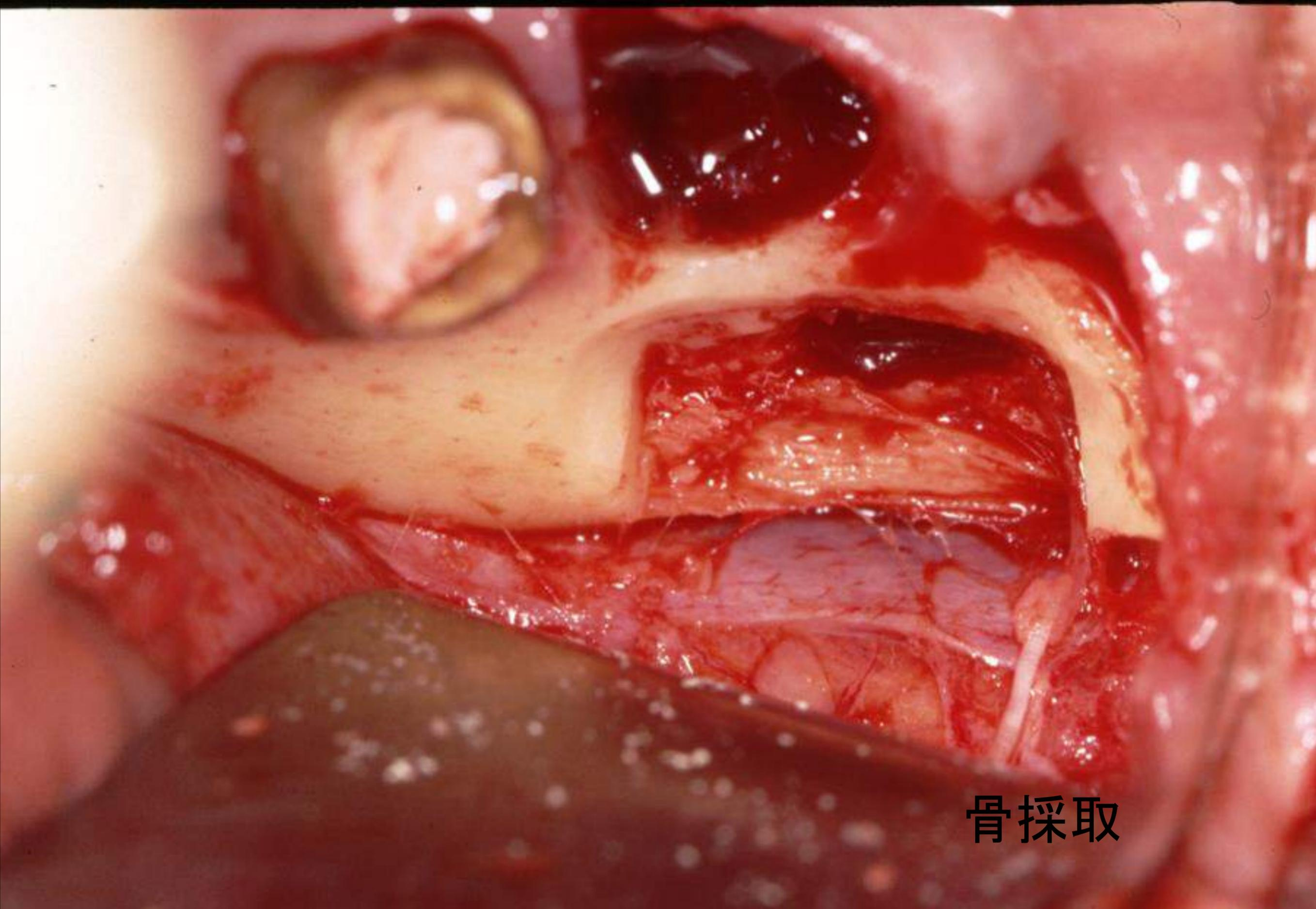

骨採取



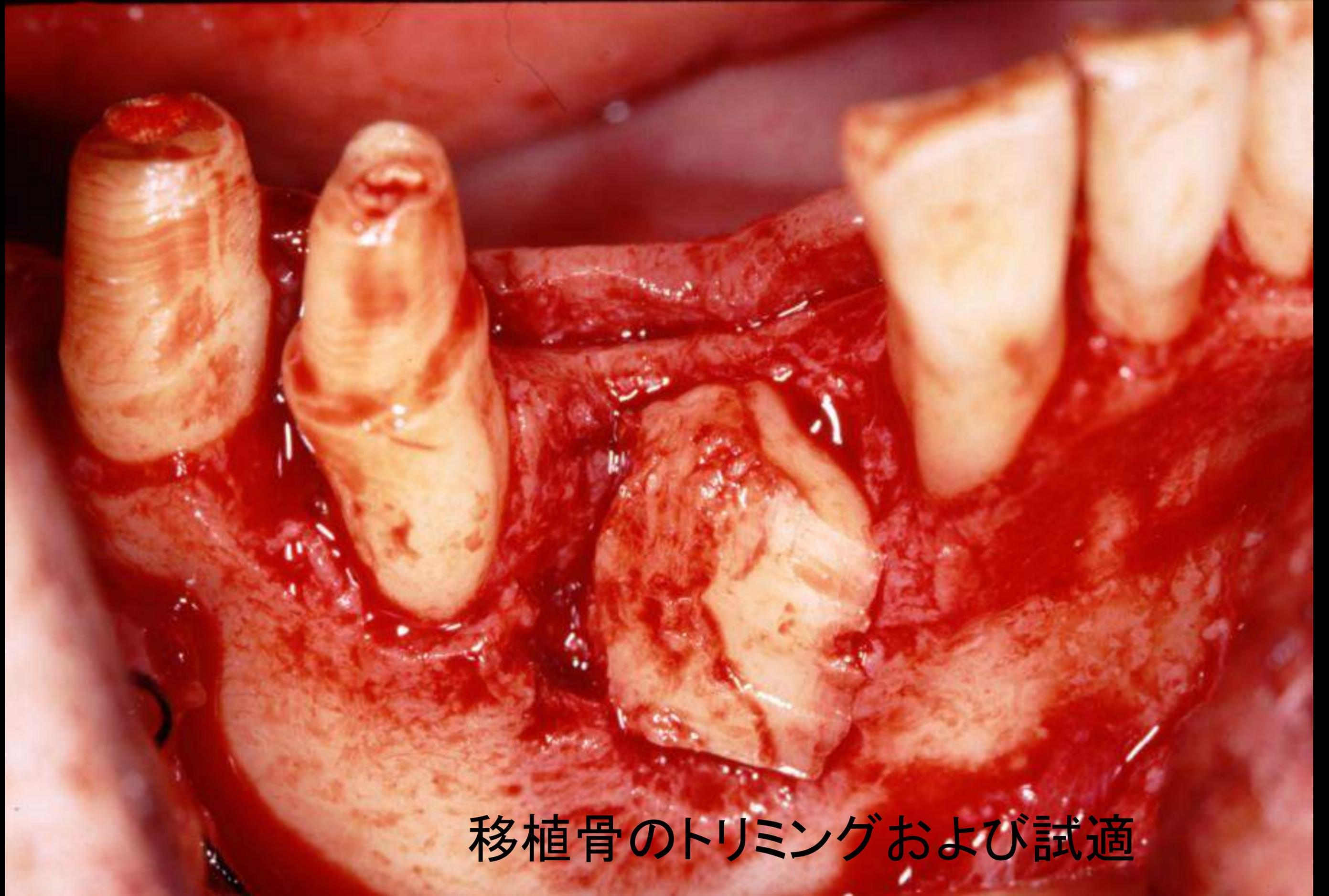

移植骨のトリミングおよび試適

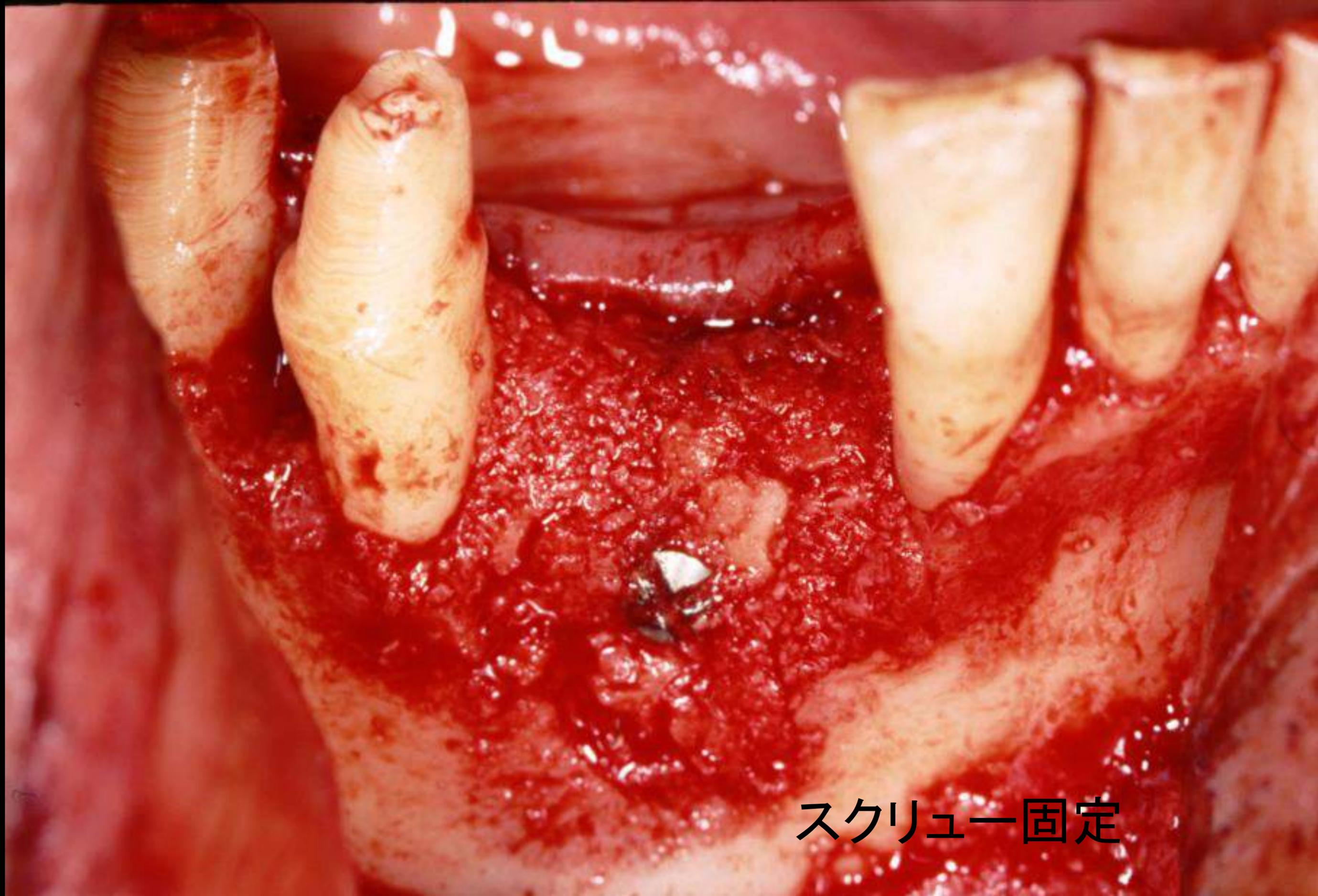

スクリュー固定



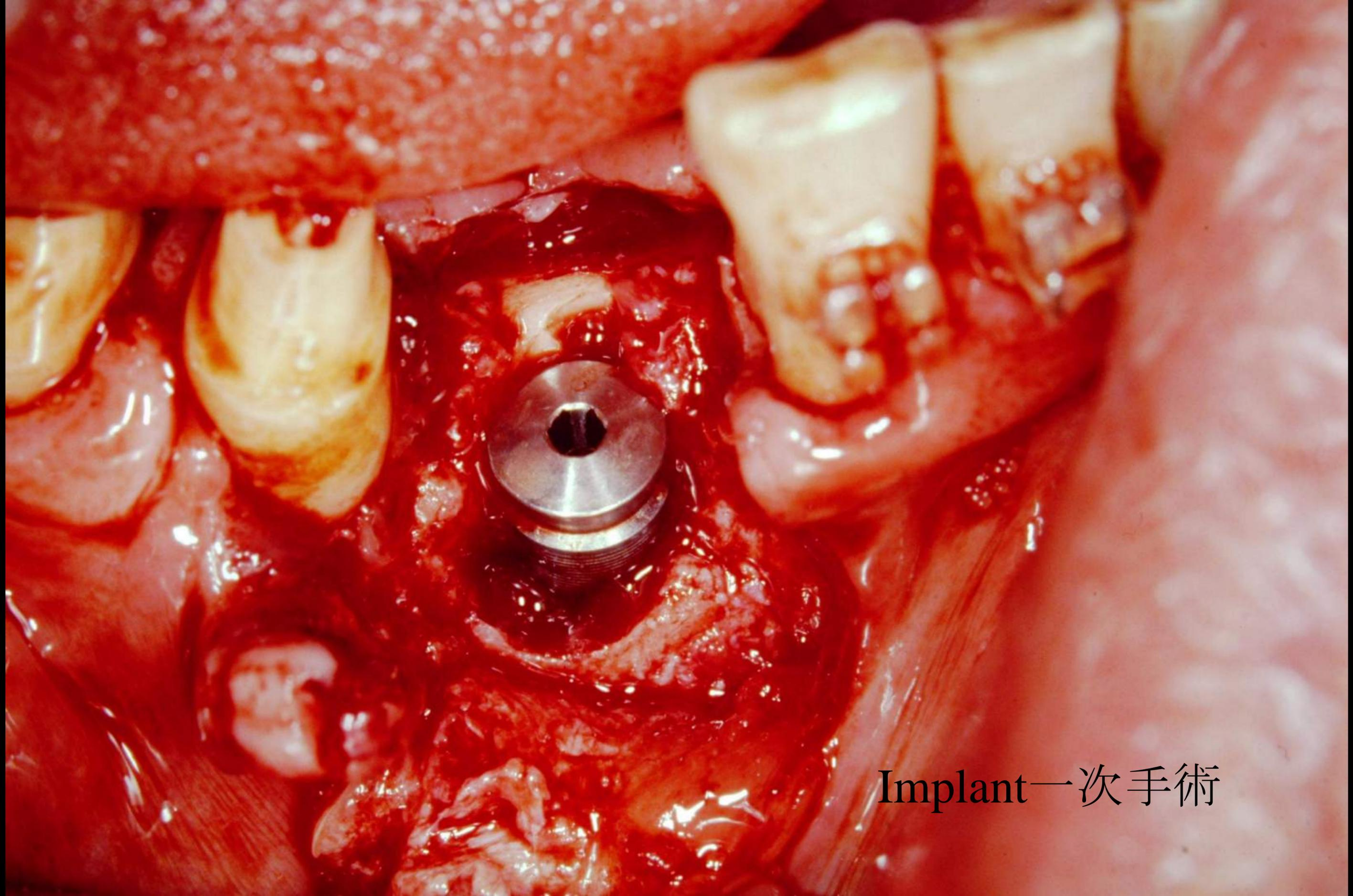

Implant一次手術



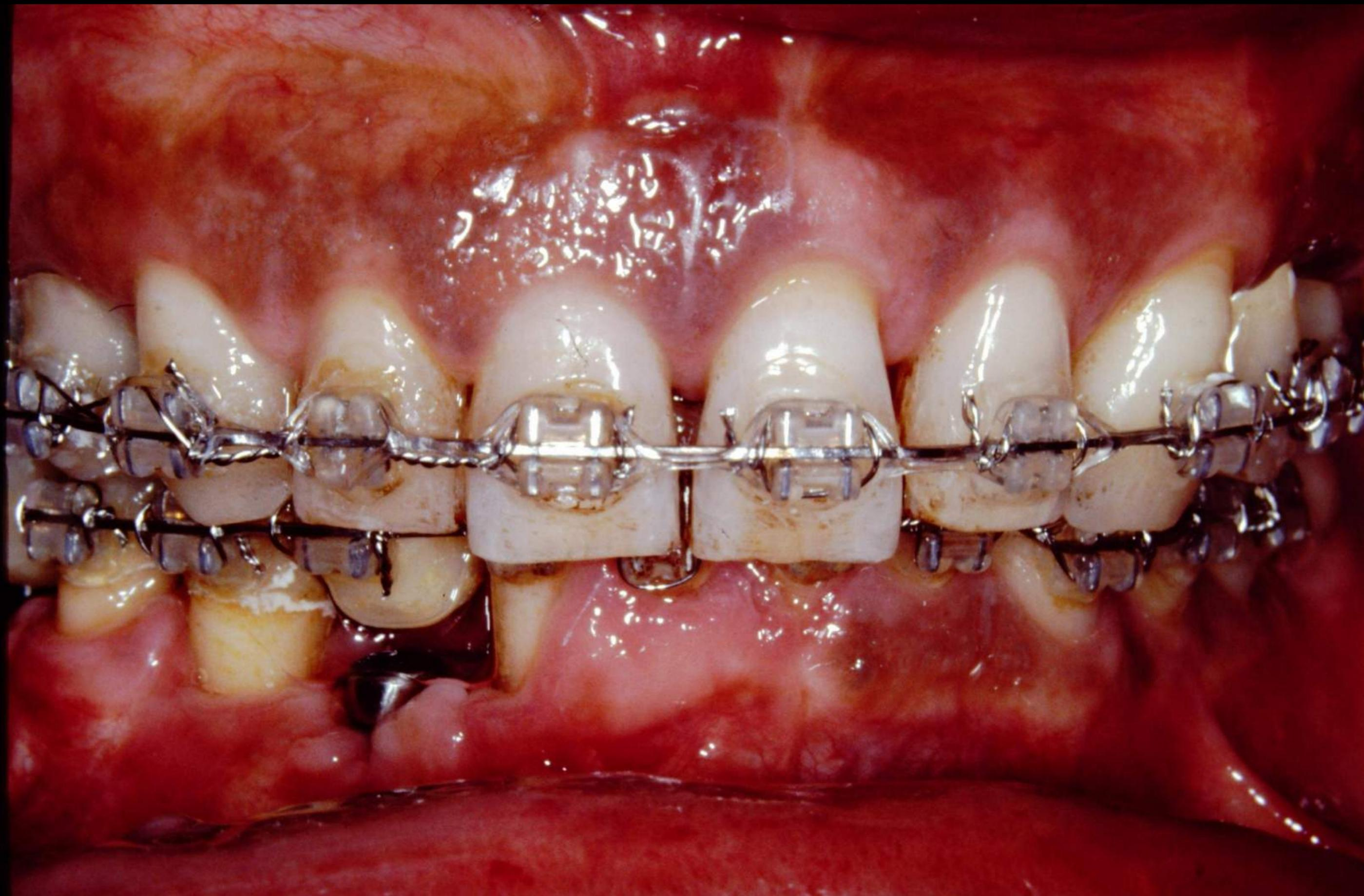

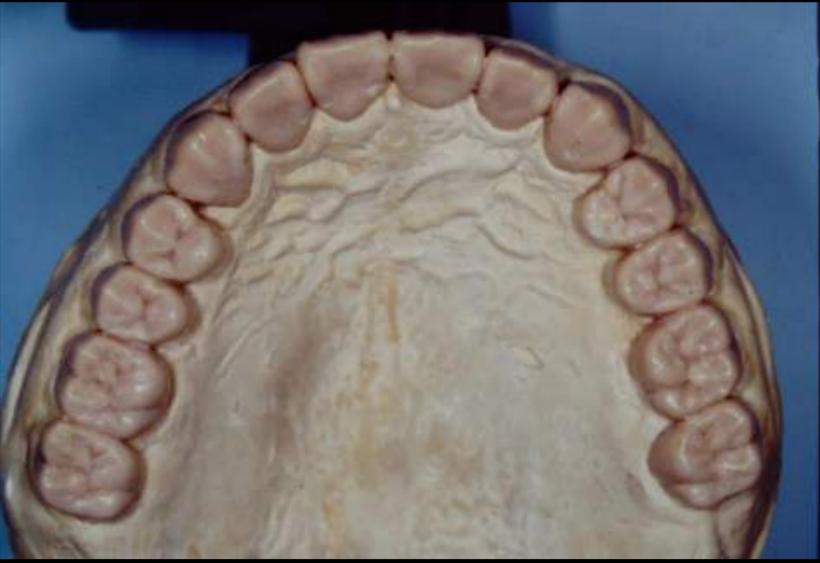

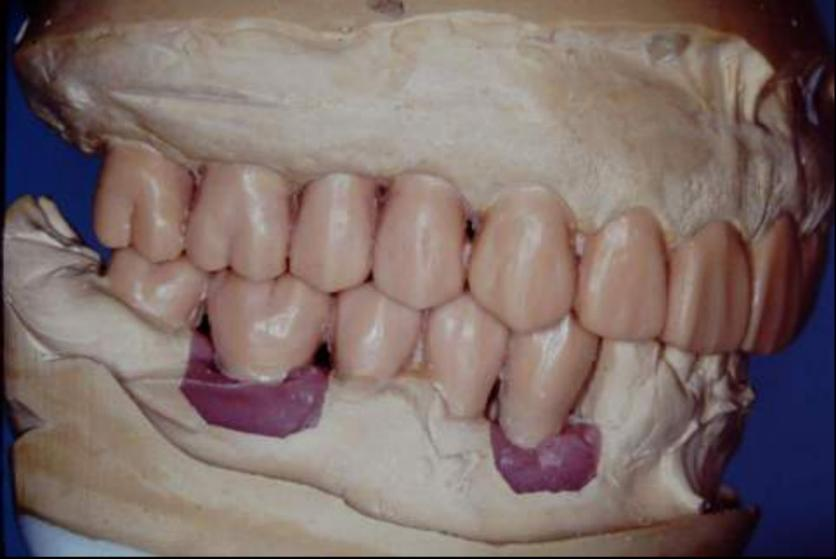

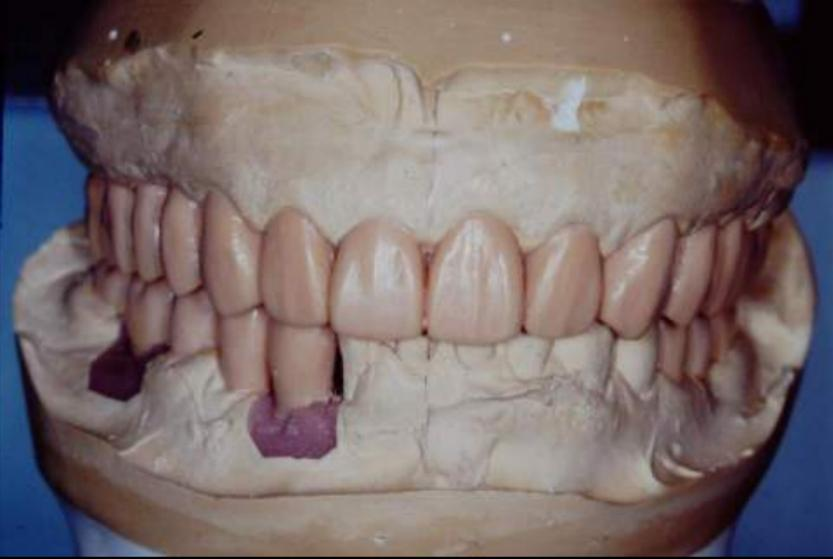

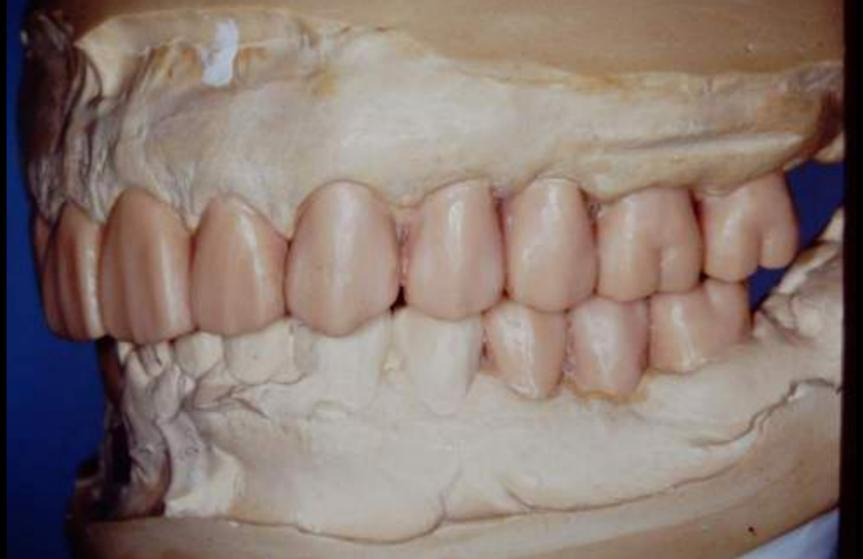

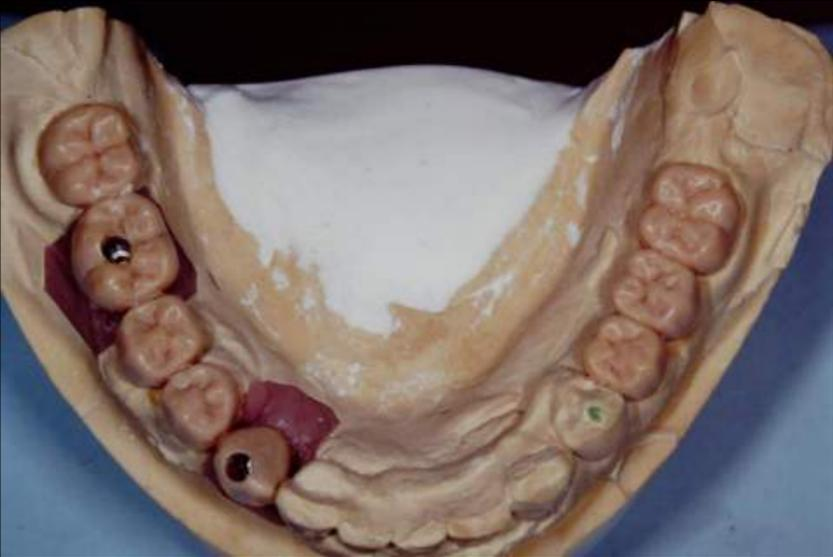

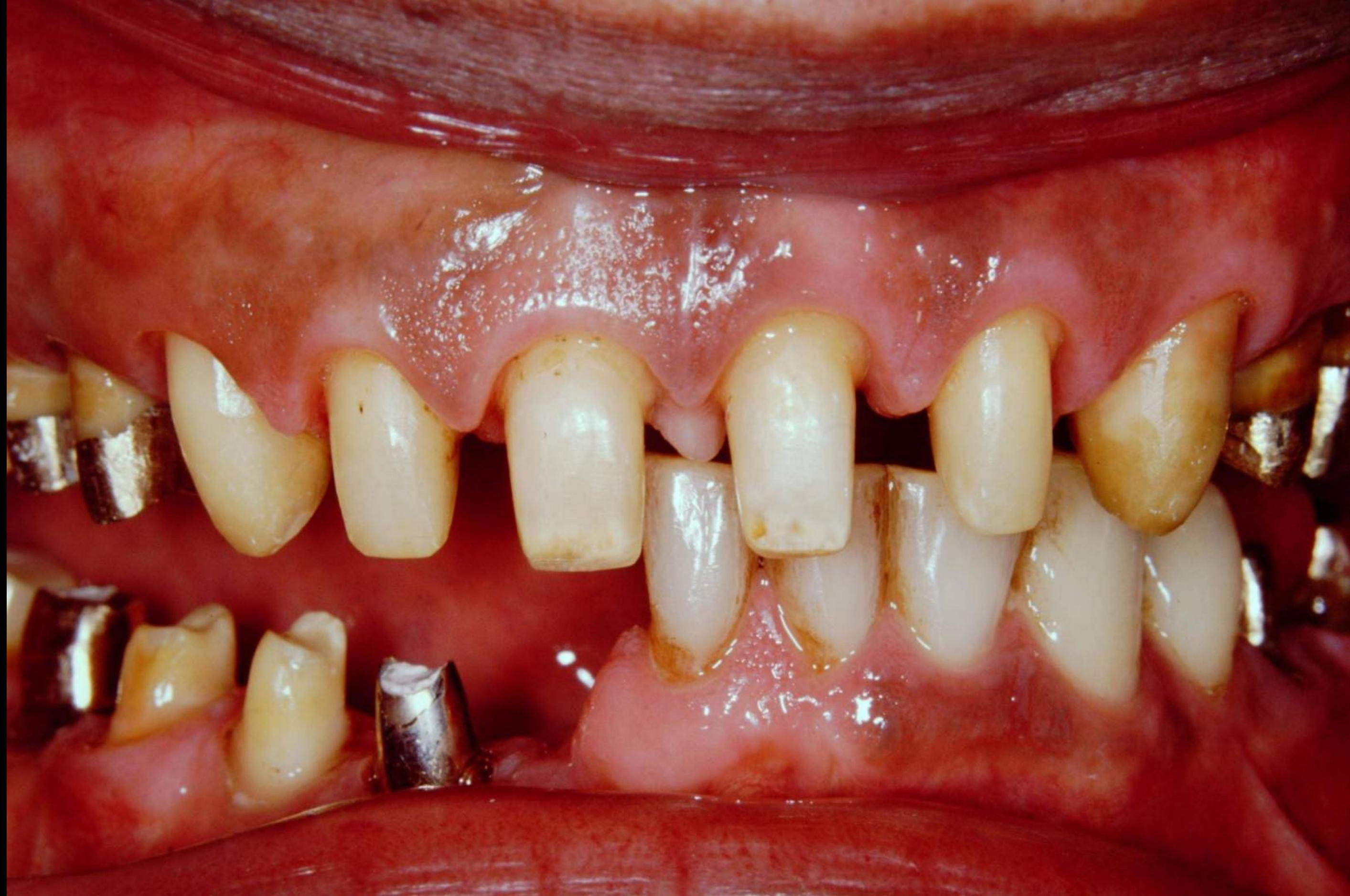

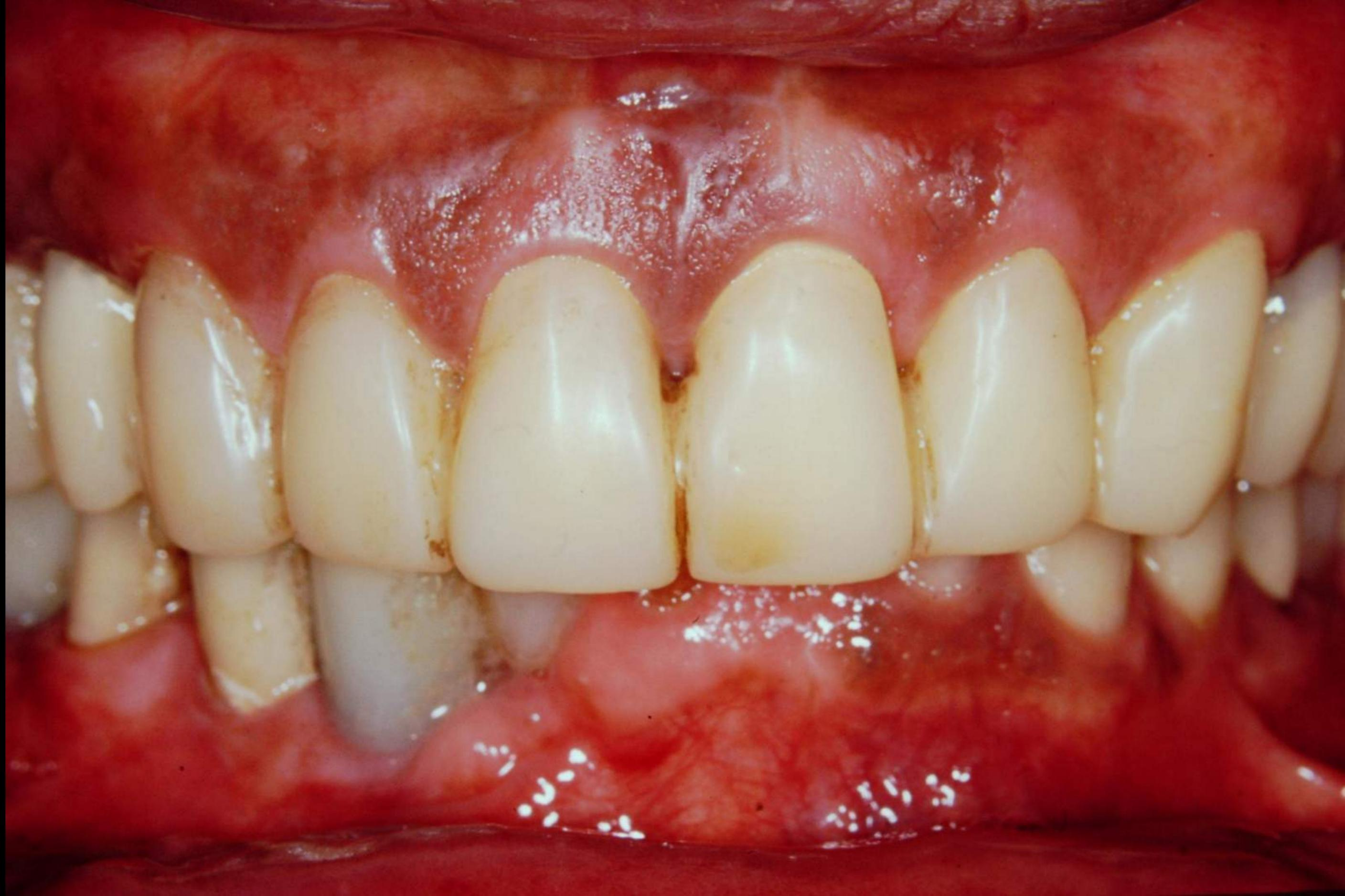

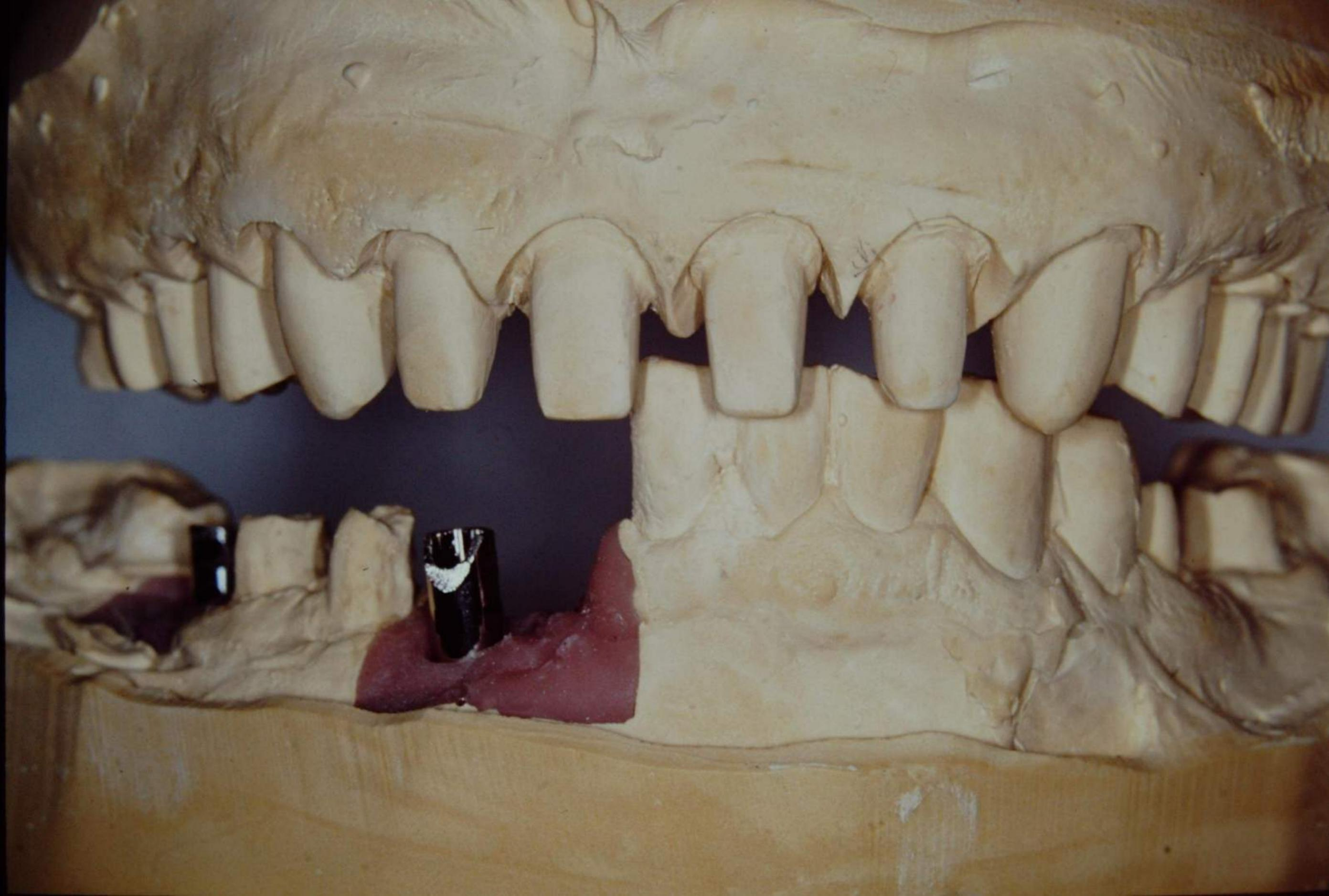

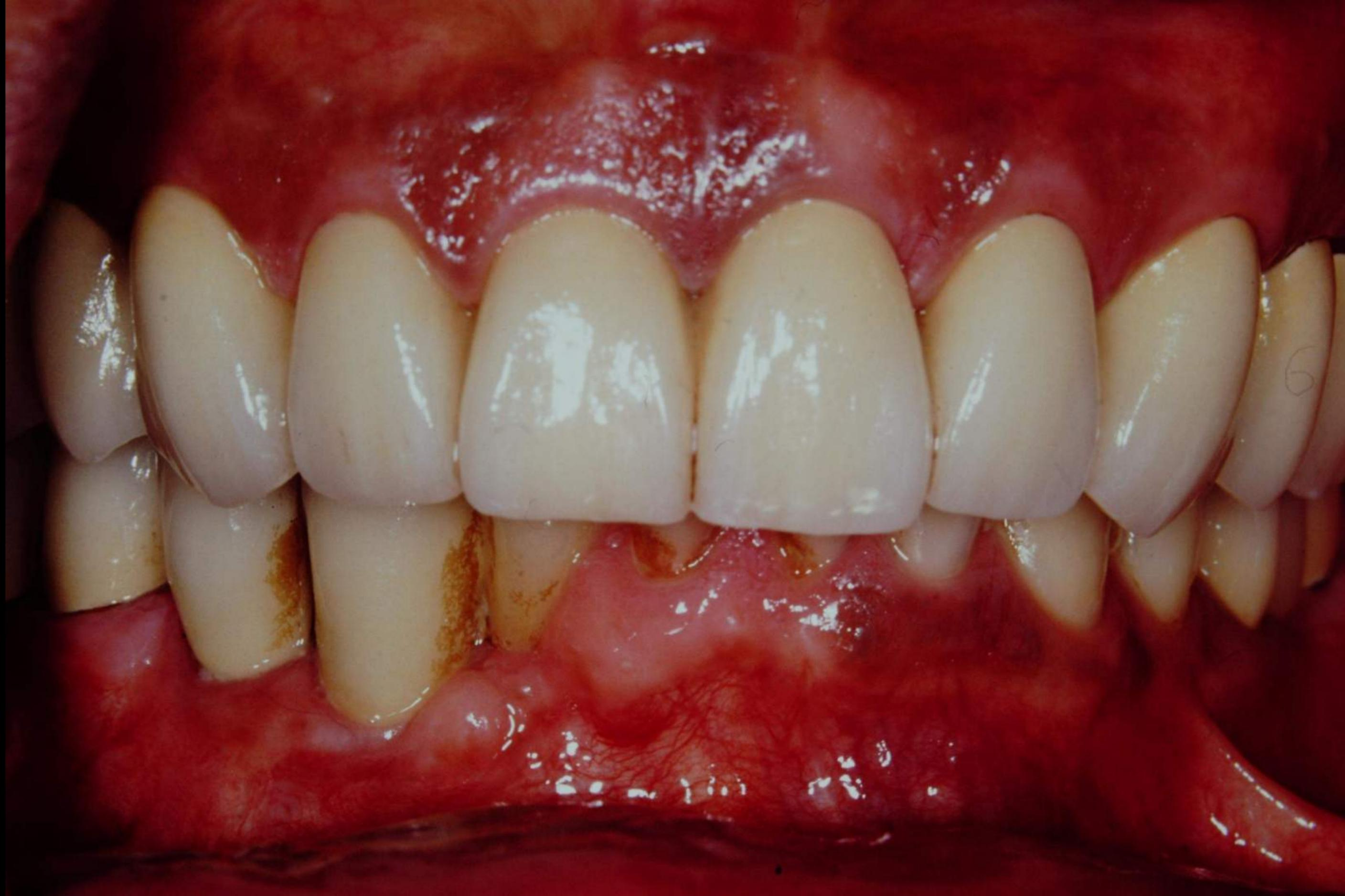

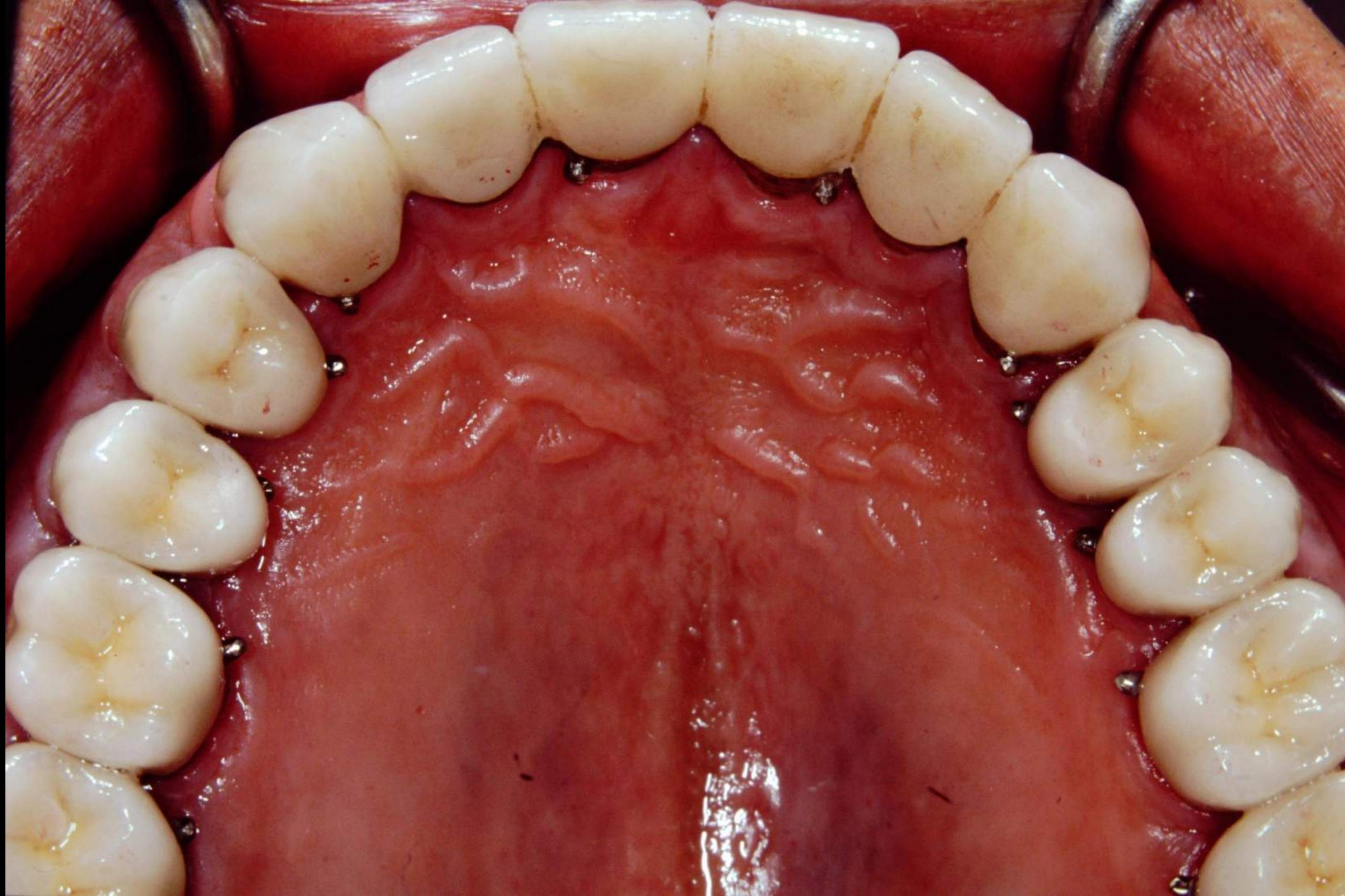

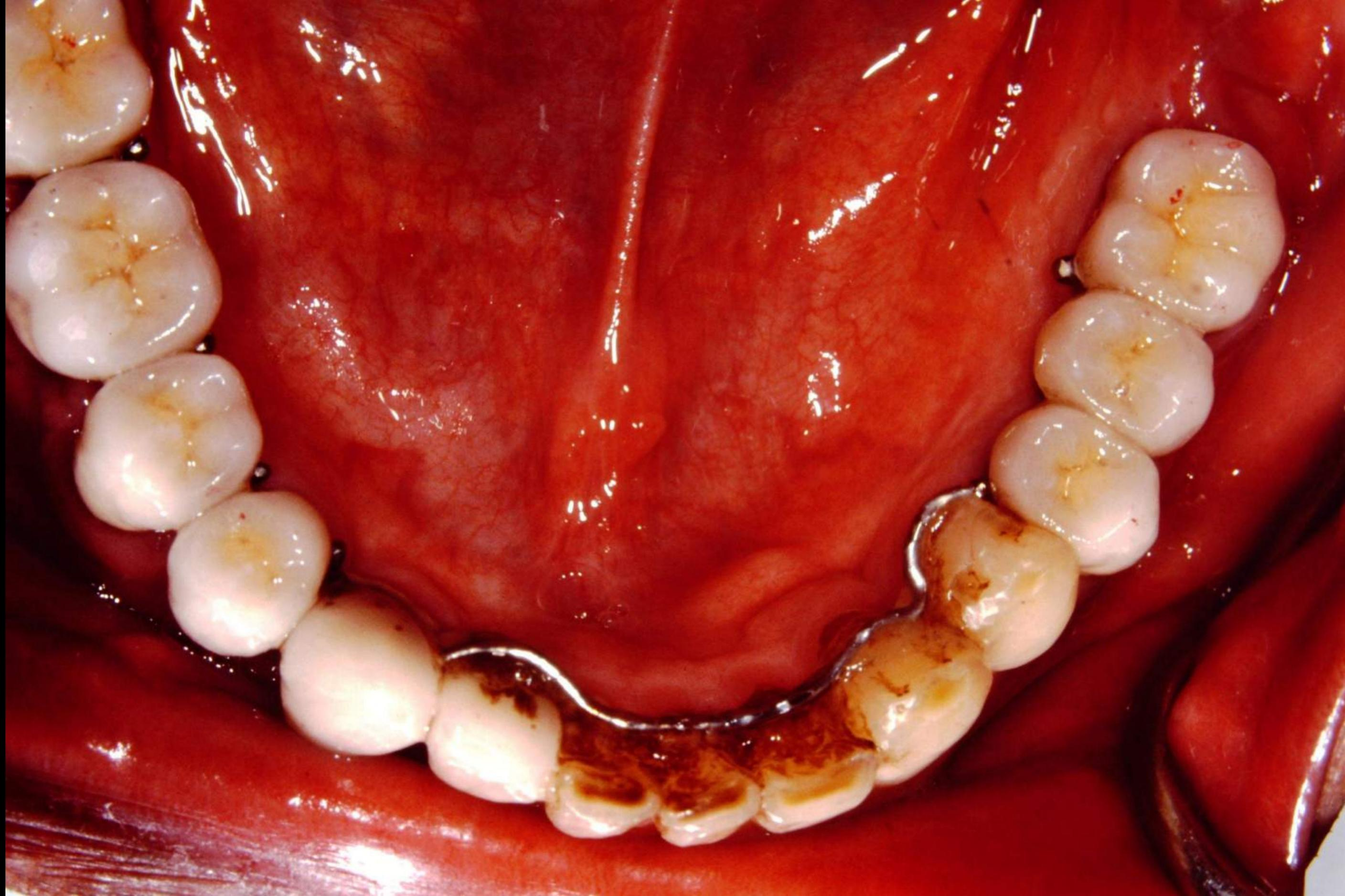

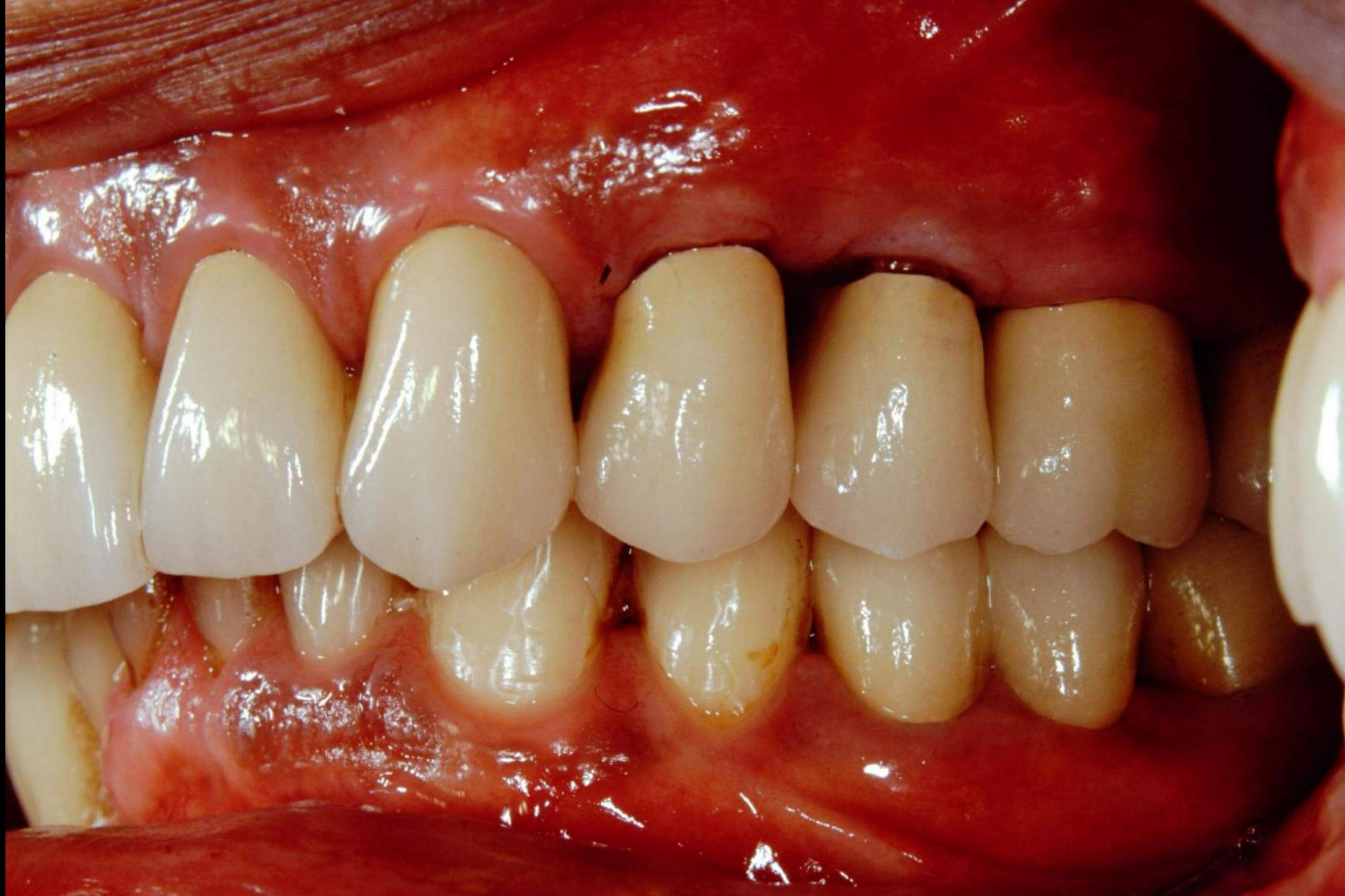

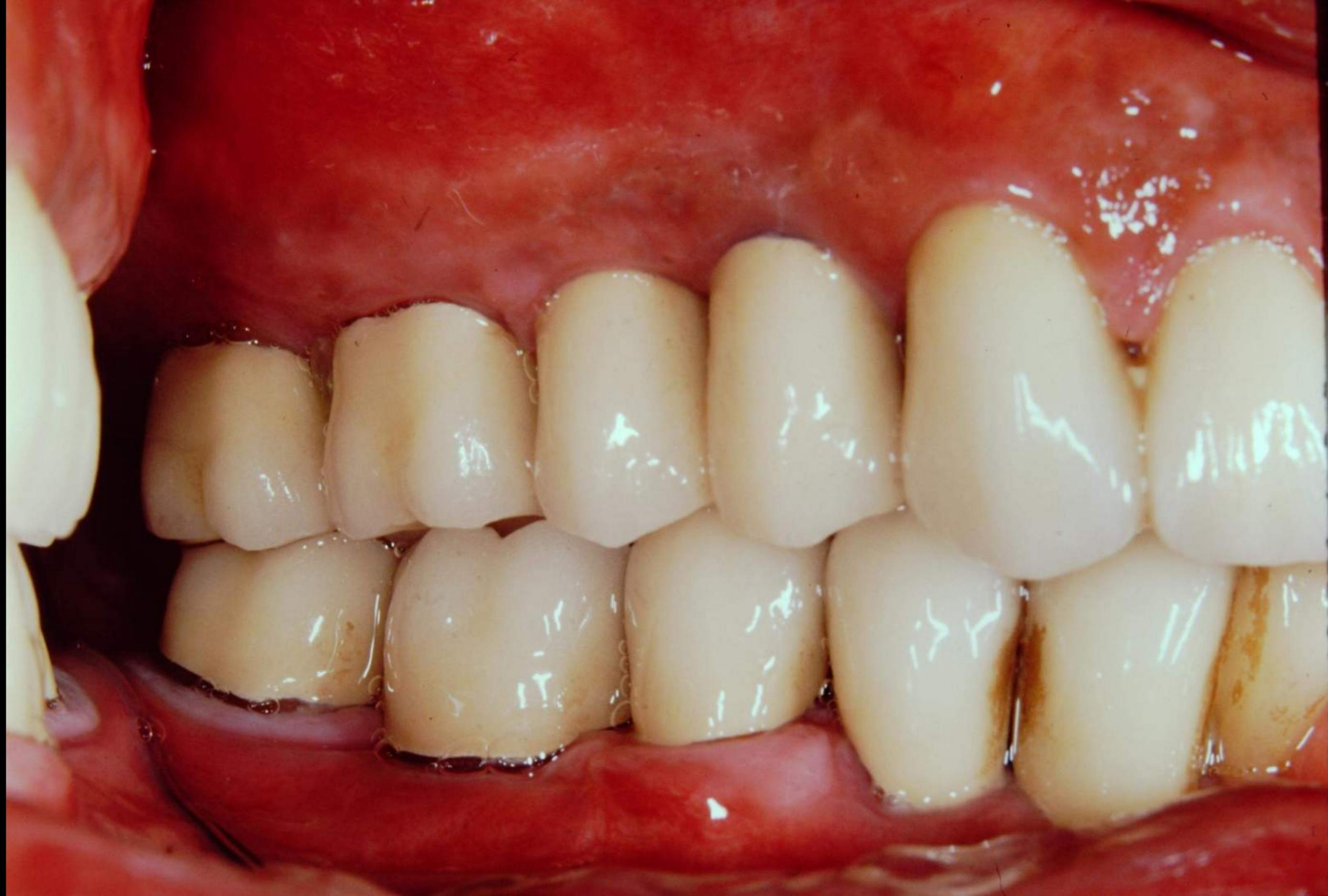

撮影日時 : 2005/02/09 17:37:44

年齢 : 44歳

医院名 : ファミリーデンタルイシダ

撮影者 : admin

